

Distal

Proximal



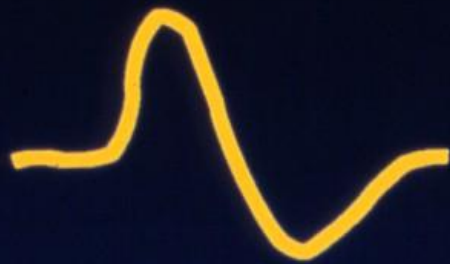

Complete
Neurapraxia



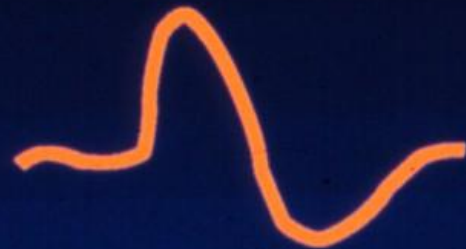

Incomplete
Neurapraxia



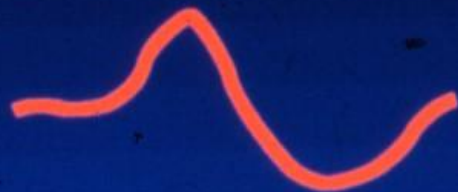

Axonostenosis

Axonocachexia



Axonotmesis

5K
 2ms
 - T₇₀ G²
 - T_{total} G²
 - G₁ G² 450
 1000



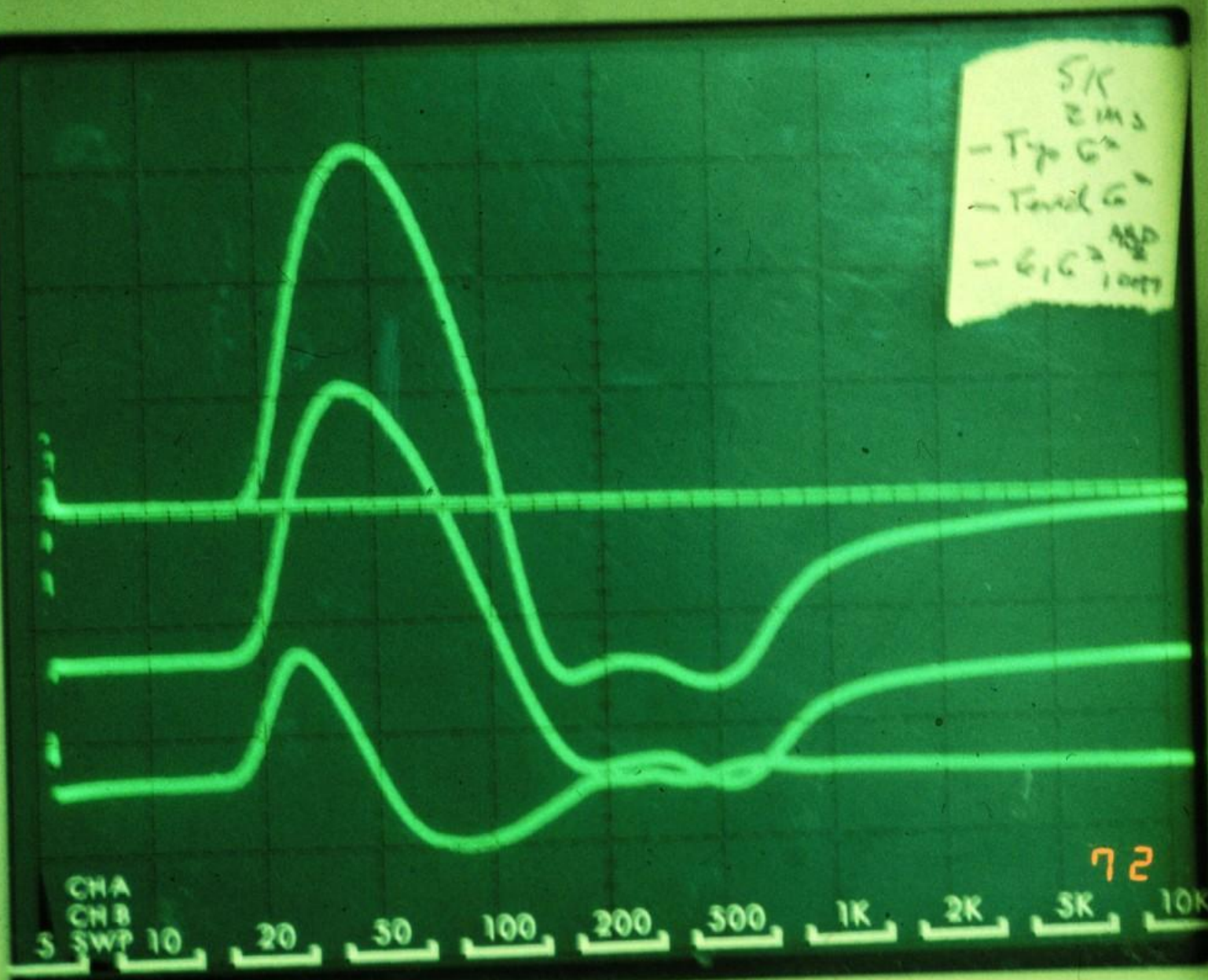

72

6 25



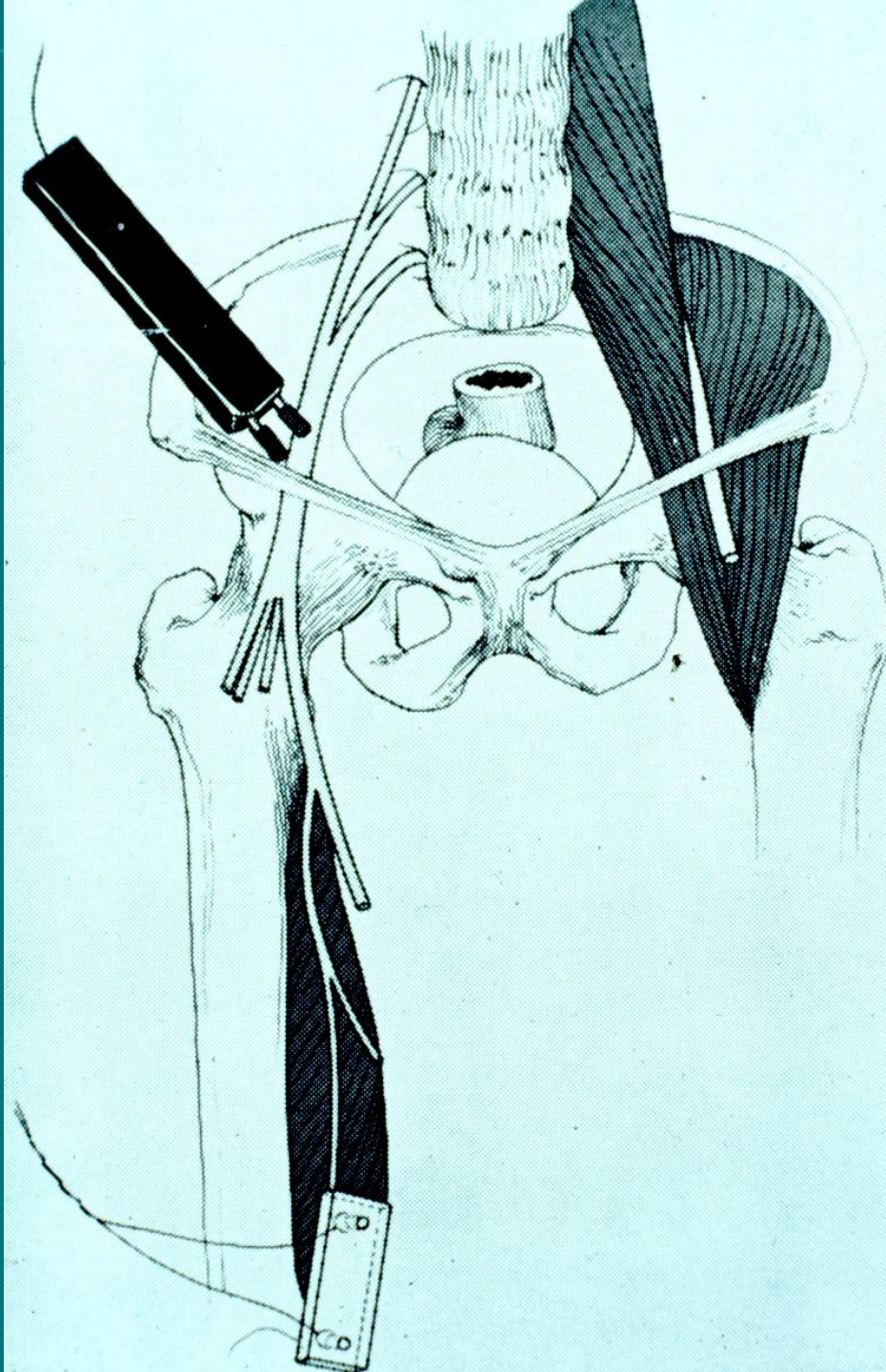

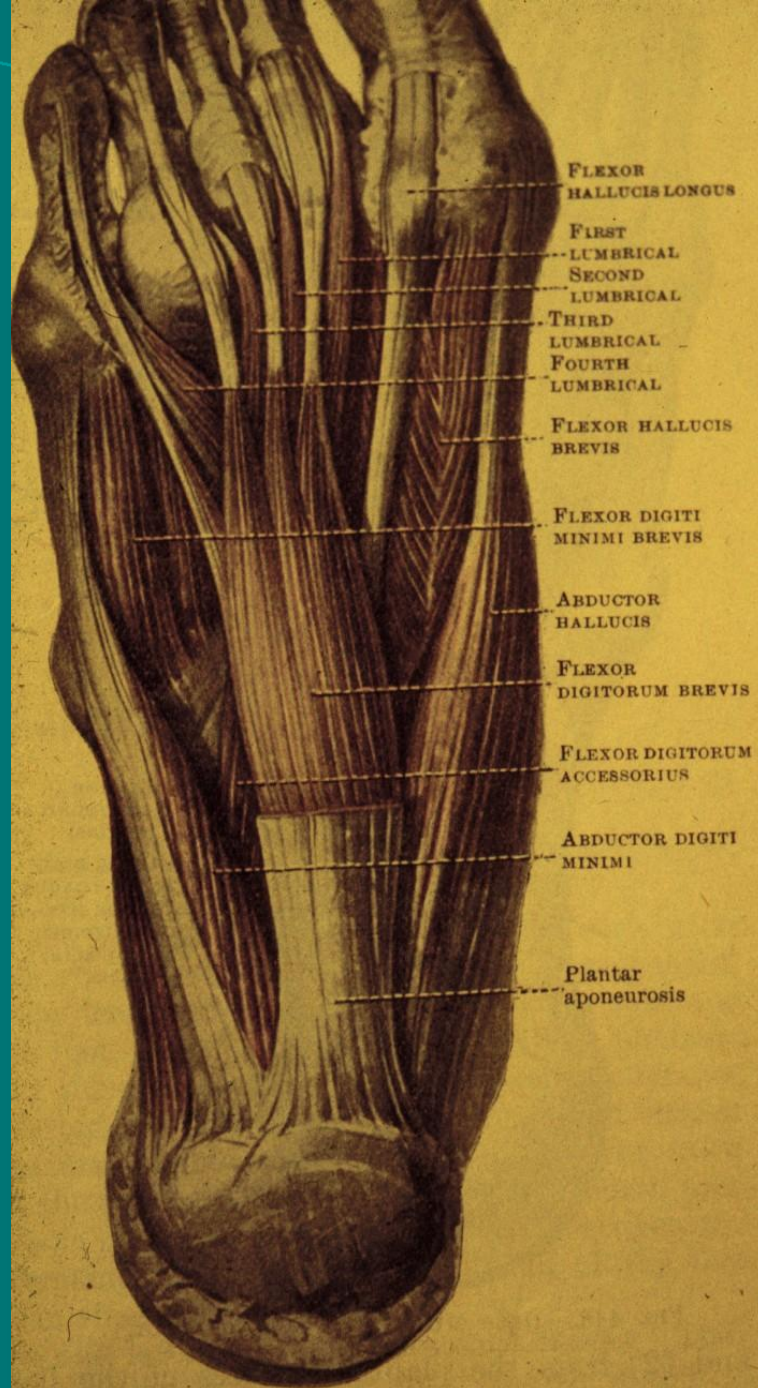

FIG. 445.—SUPERFICIAL MUSCLES OF SOLE OF FOOT.





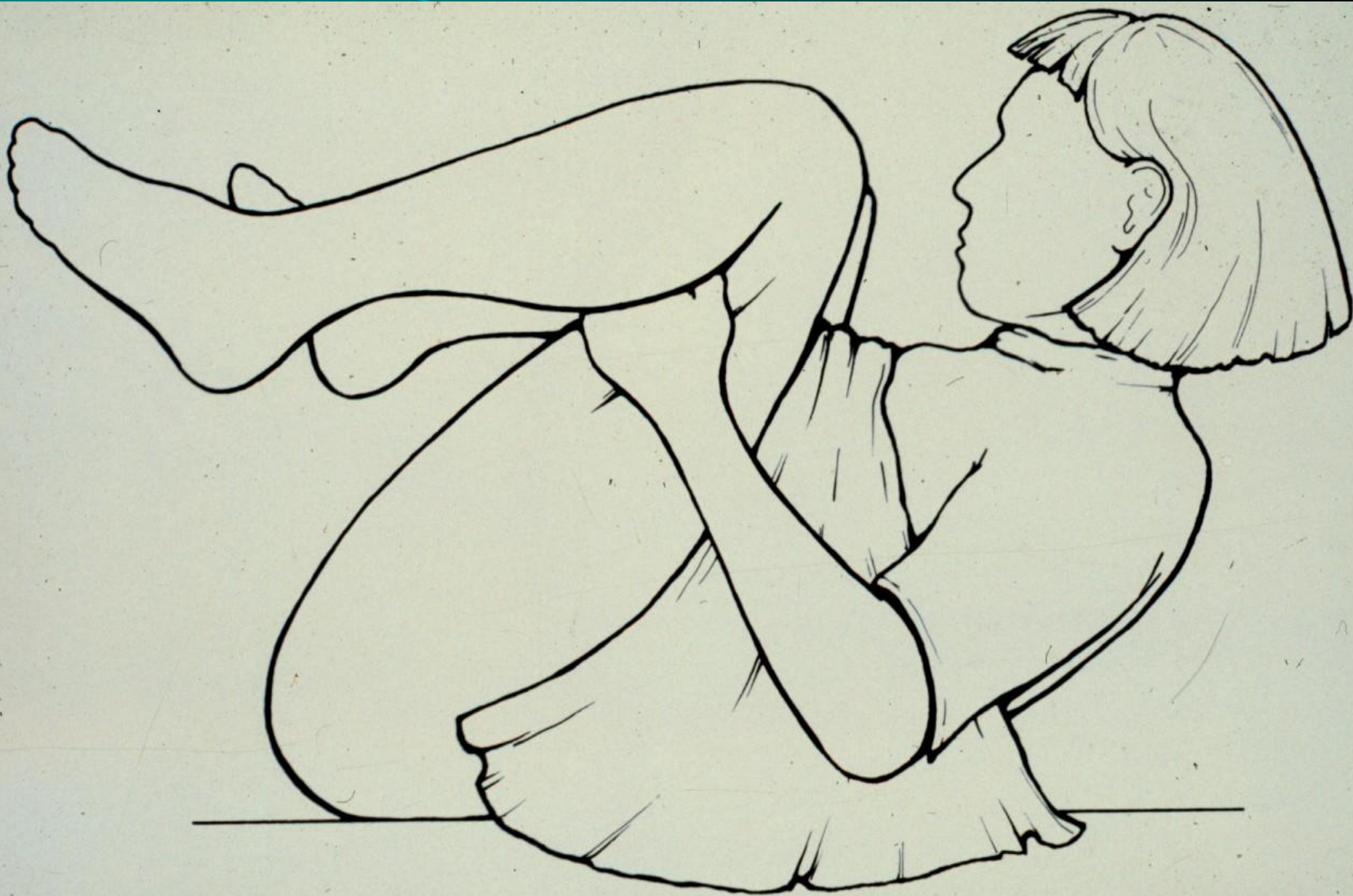

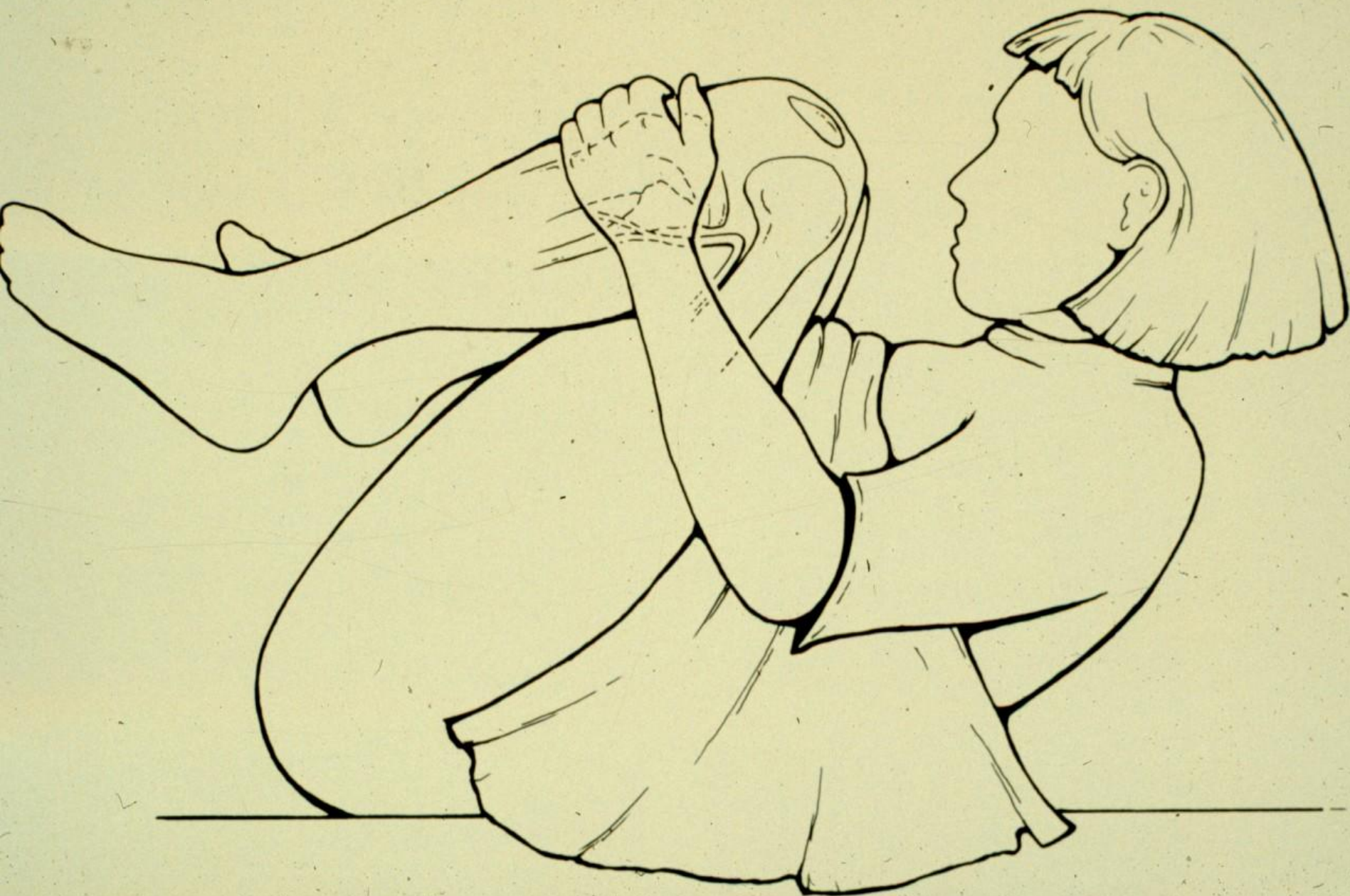

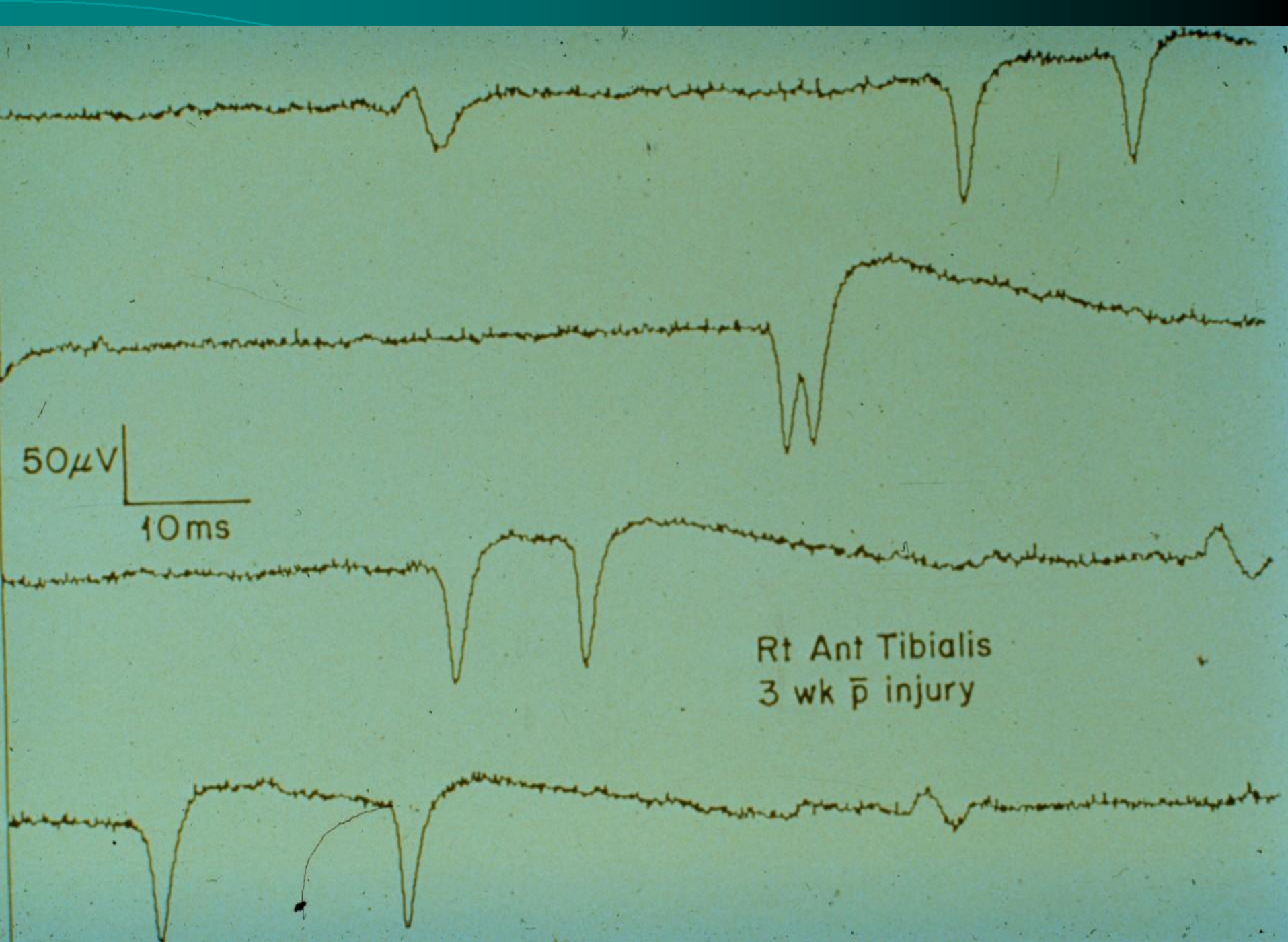

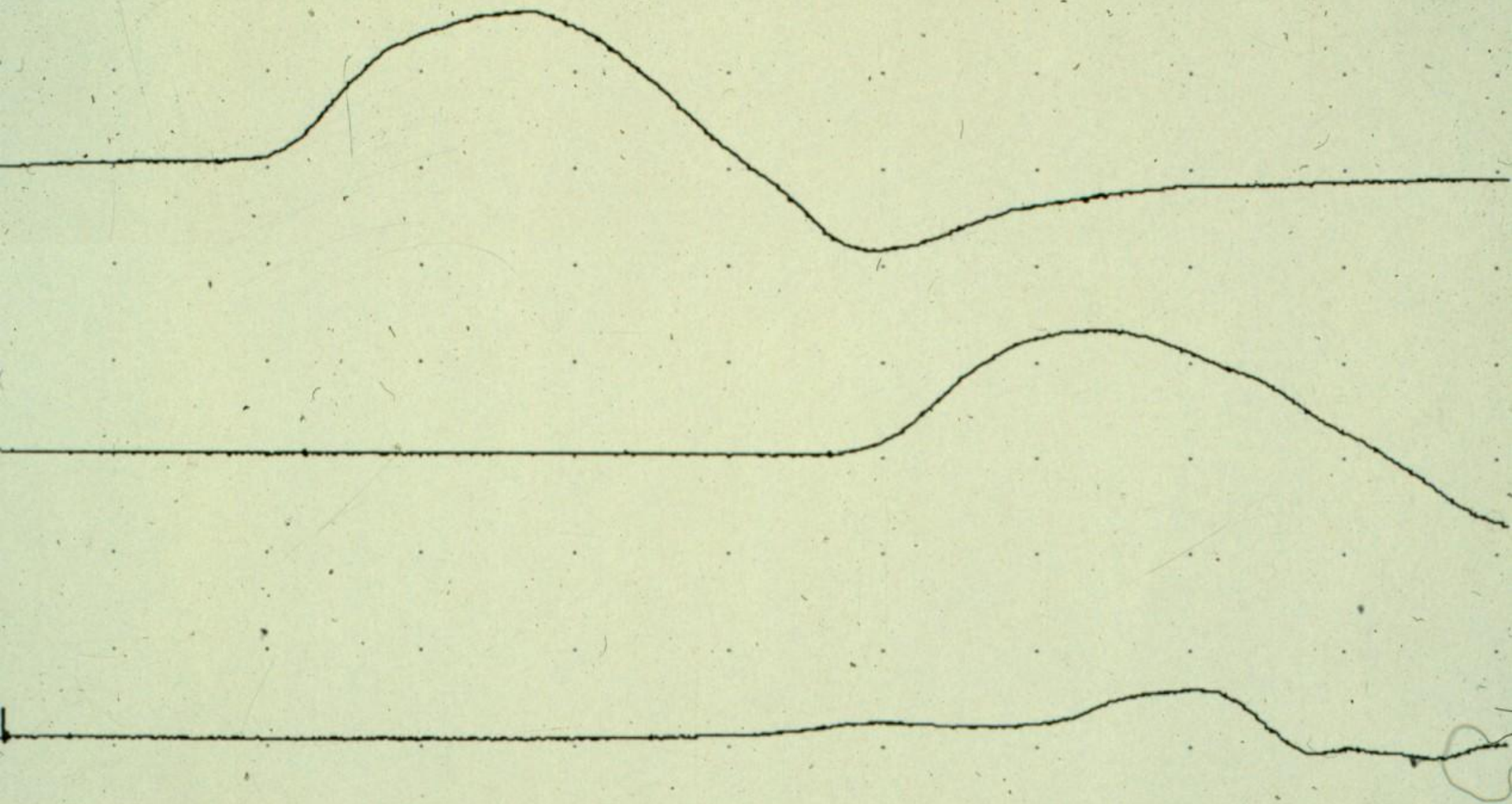

2mV
2ms

Rt Peroneal
3 wk p̄ injury





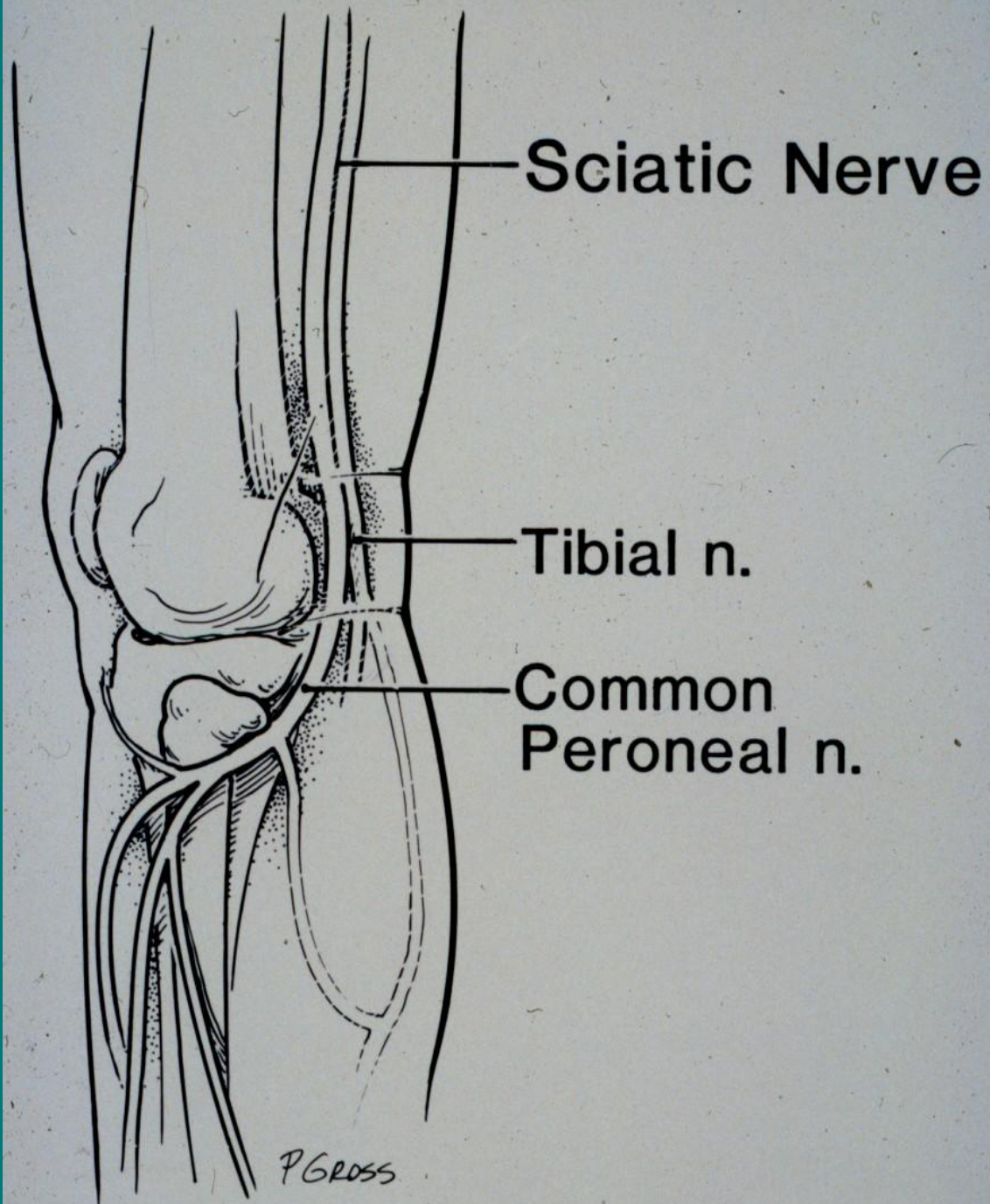

Crossed Leg Palsy



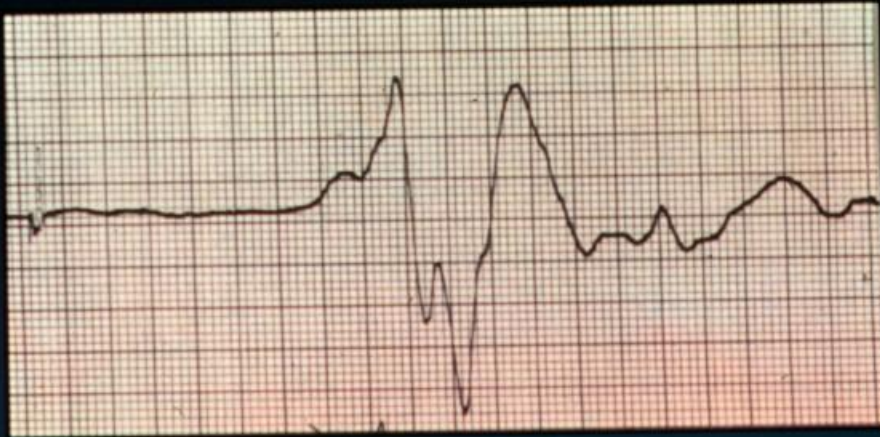

Above Knee



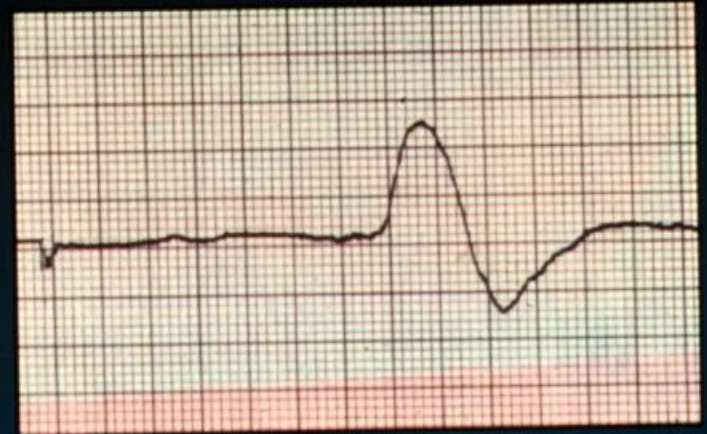

Below Knee



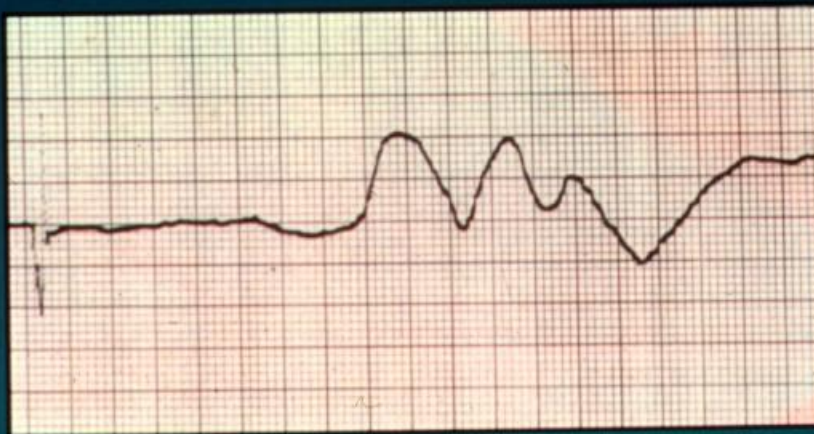

At Knee



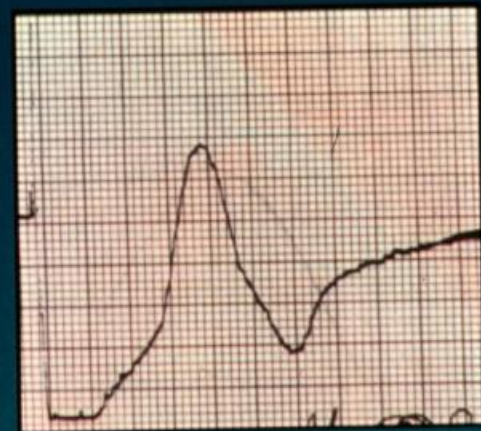

Ankle

65♀ P.M

PER .5K 36cm



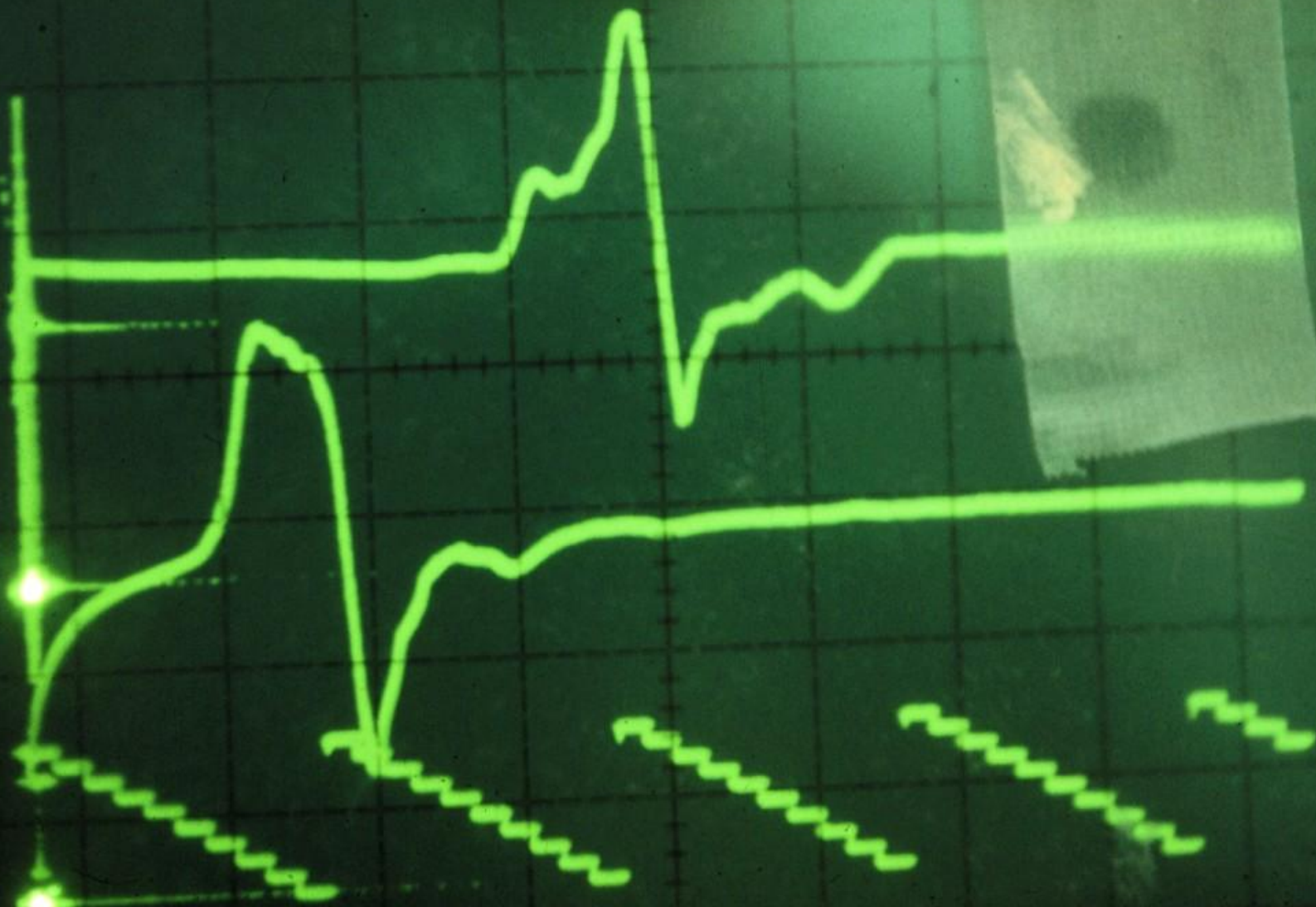

Strawberry Pickers Palsy



3/PL46
PERL.
L. Good
R. Fair



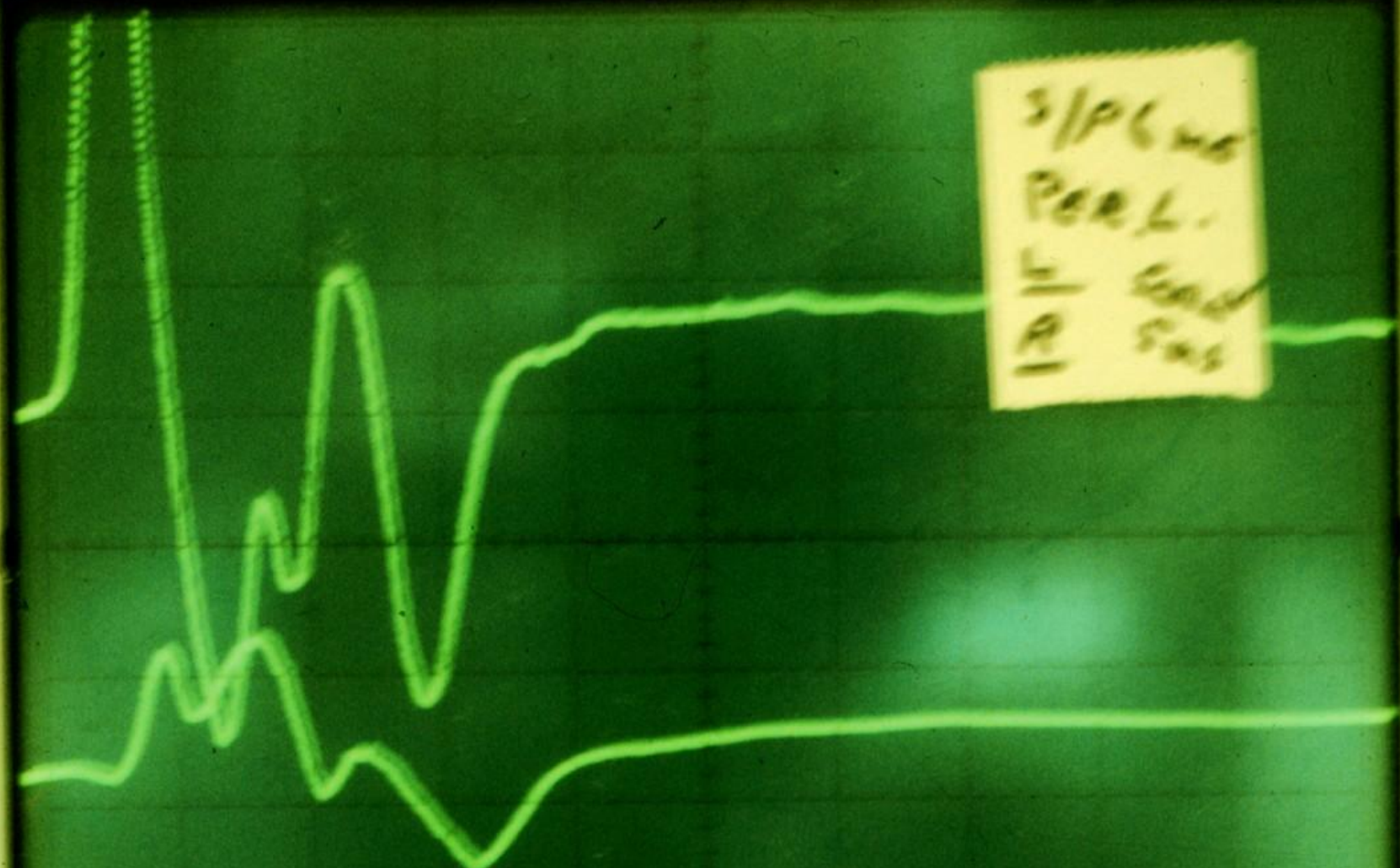

CH1A
CH1B
5 SWP 10 20 50 100 200 500 1K 2K 5K 10K

↓ 3 Ch 1 1.0mV 5ms 025



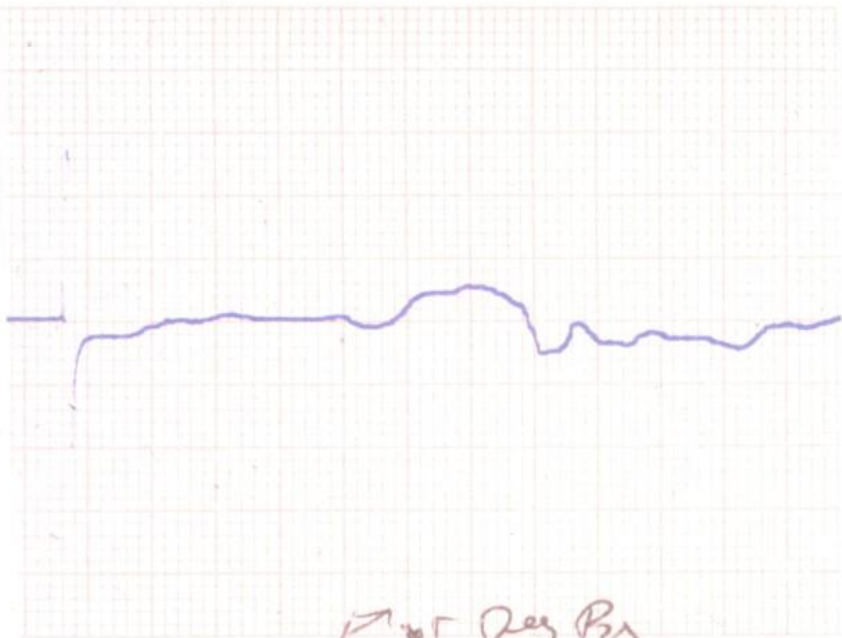

← 5 Deg P_r
Ⓟ Above knee

↓ 4 Ch 1 1.0mV 5ms 025

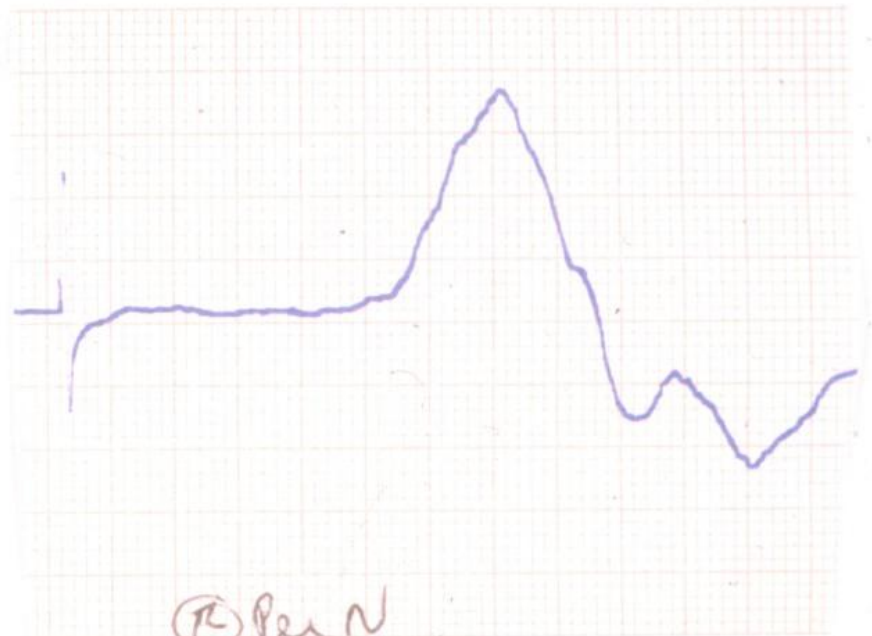

Ⓟ P_r N
Below knee

10/20/04
10:00 AM
10/20/04



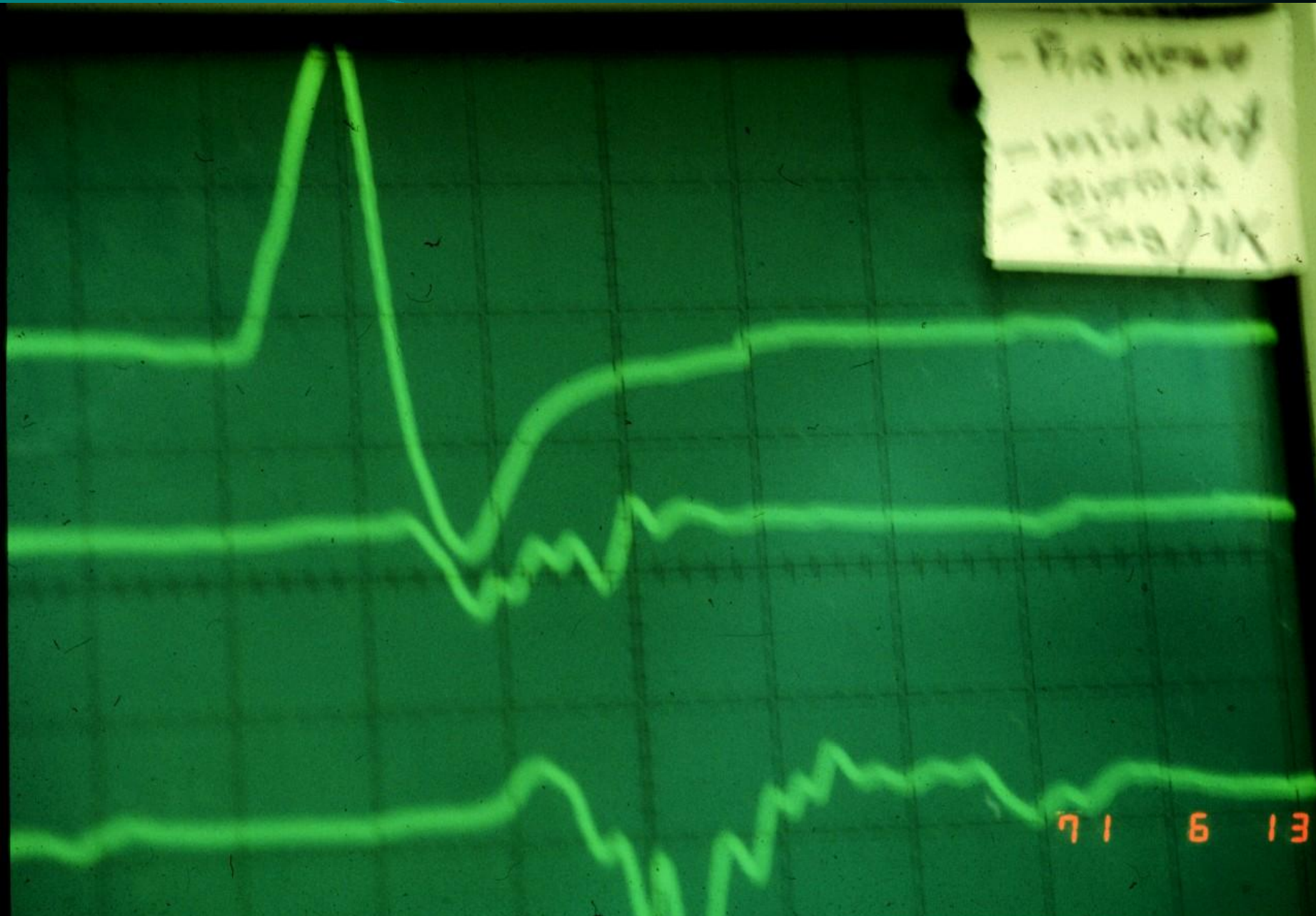

71 6 13



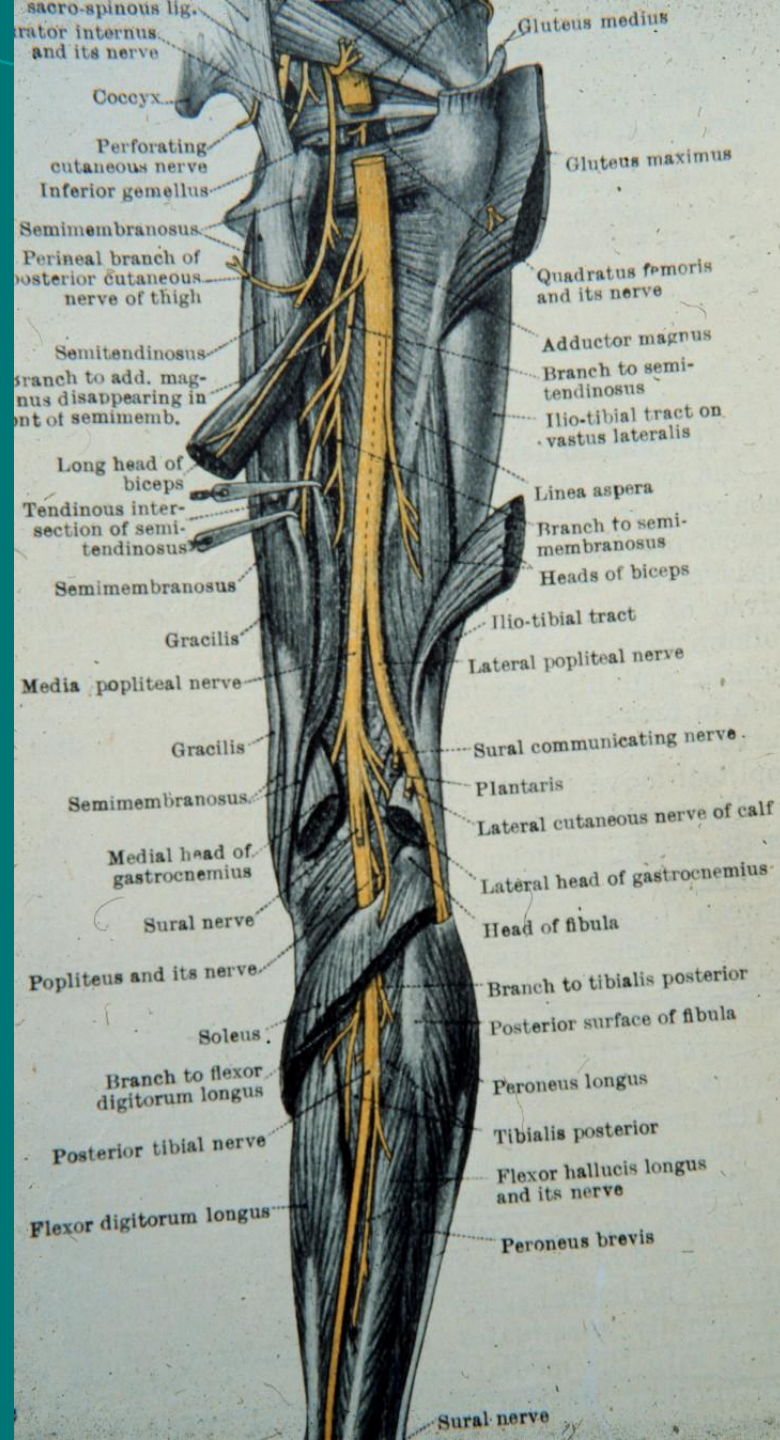

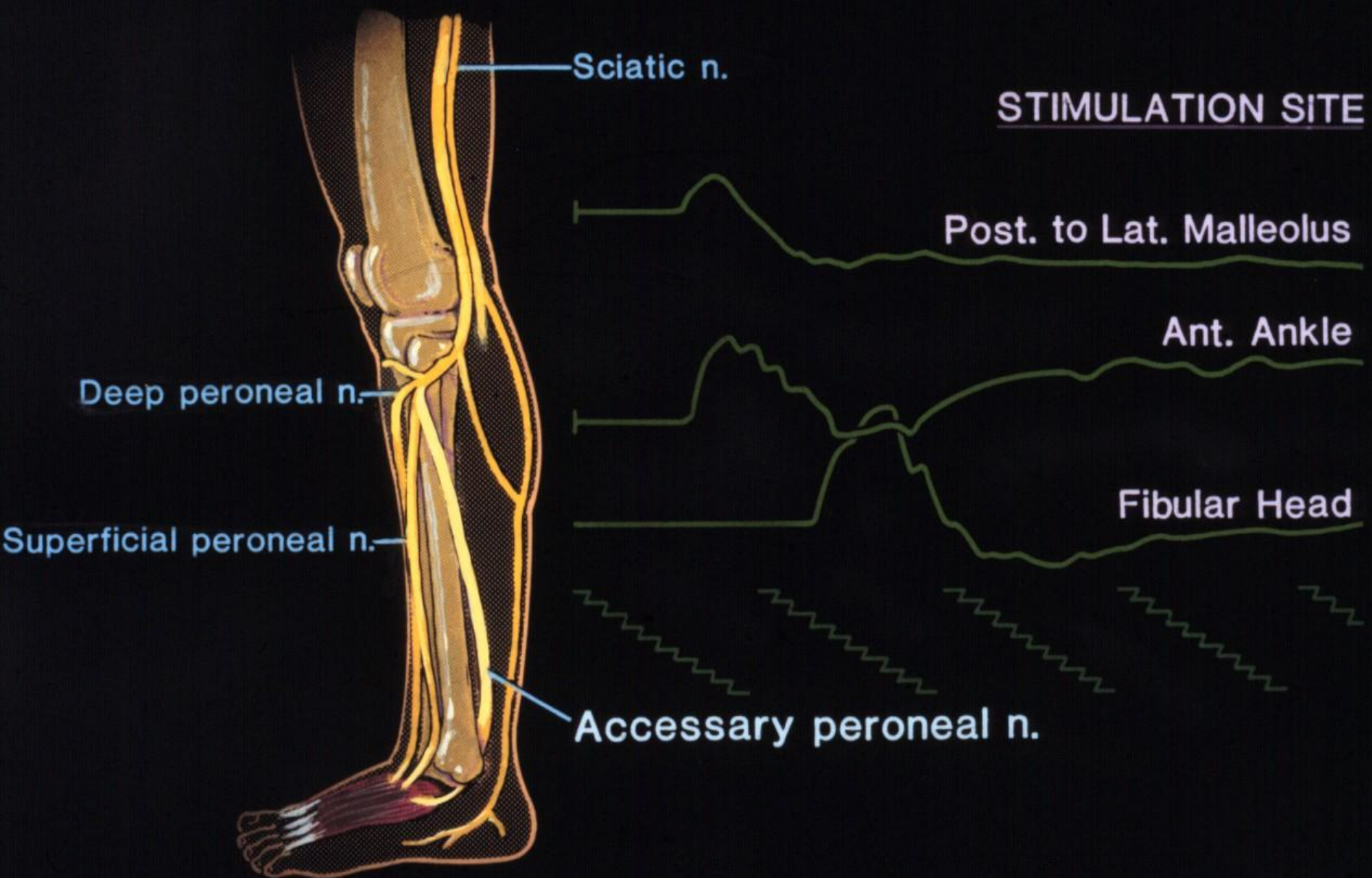

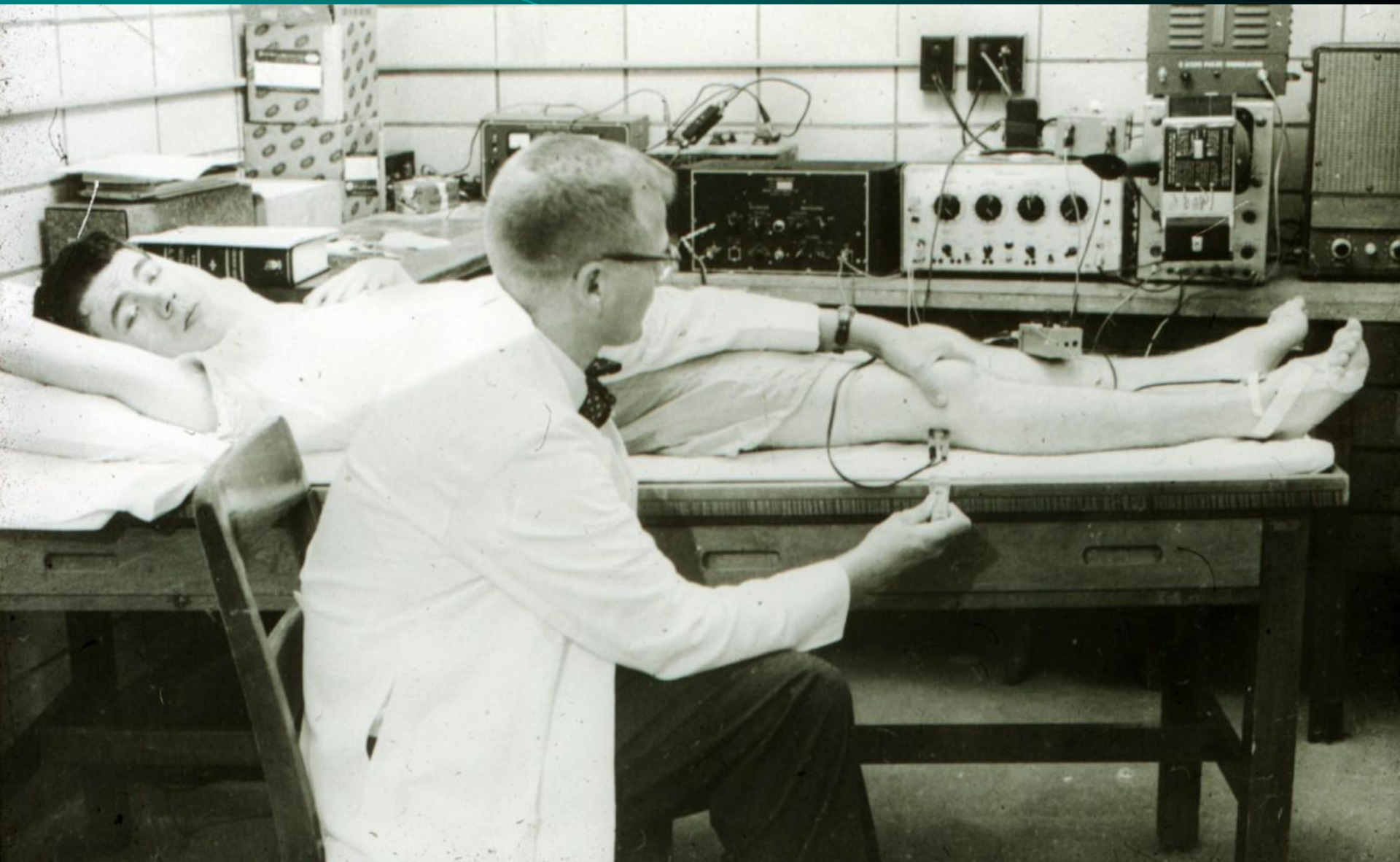

1	2	3	4



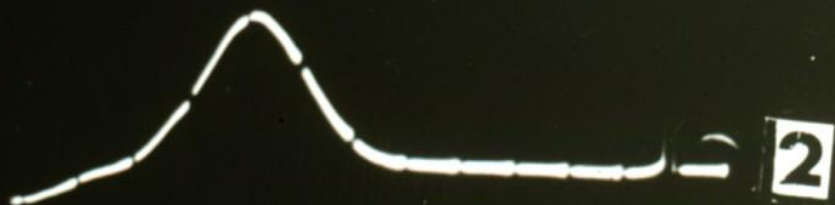

4	3	2	1







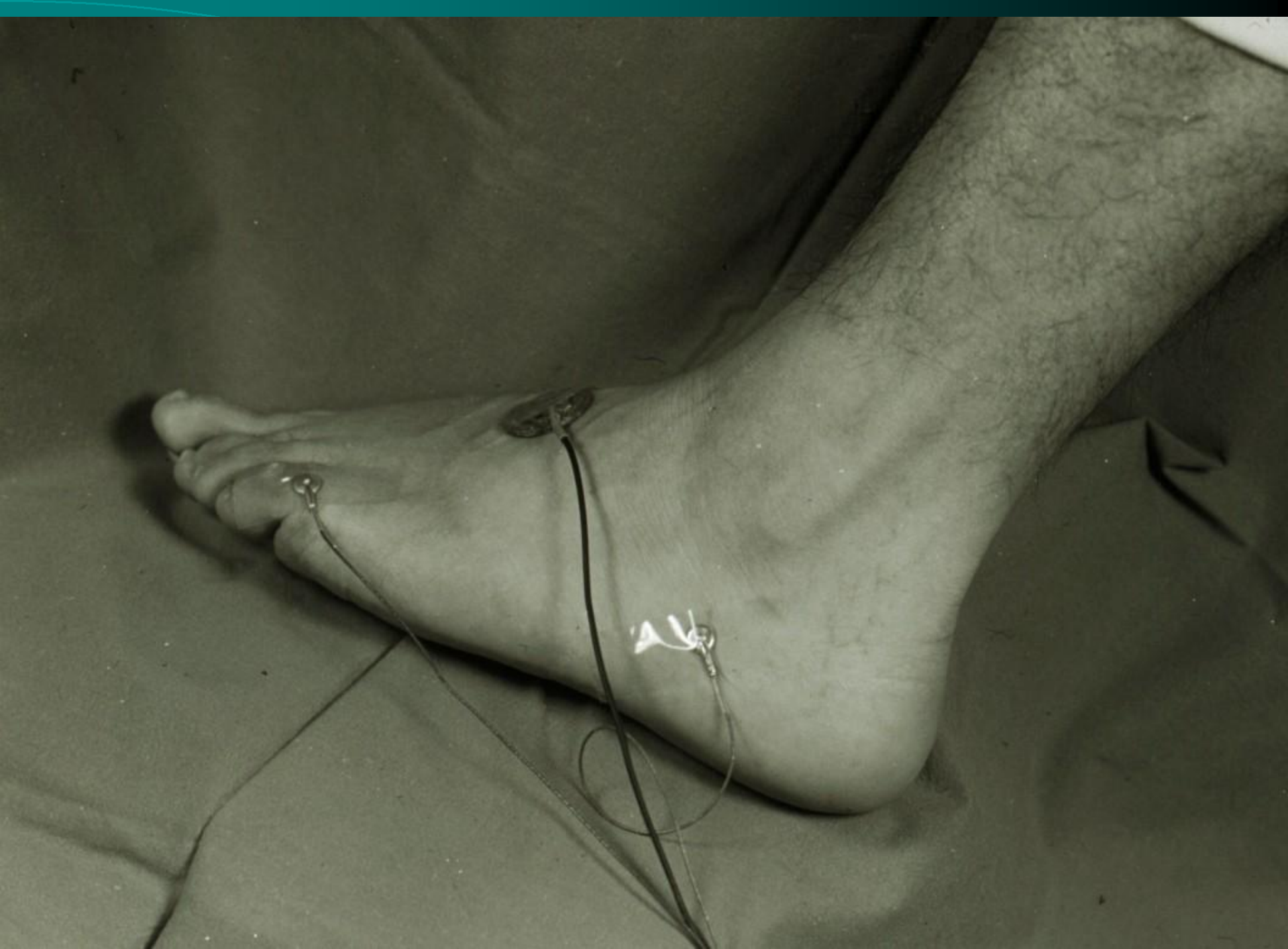

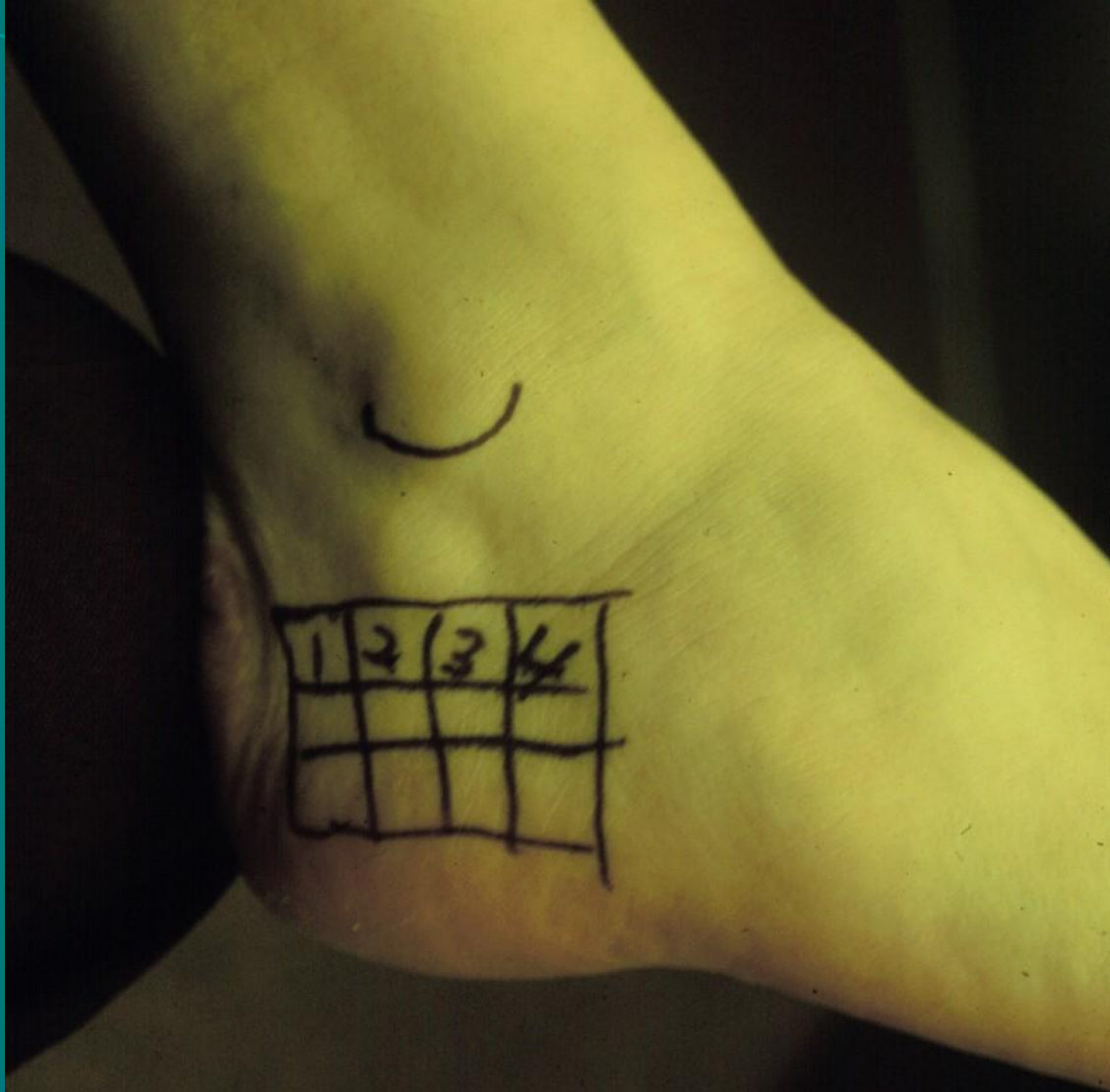

Mixed N. Trans Tarsal

